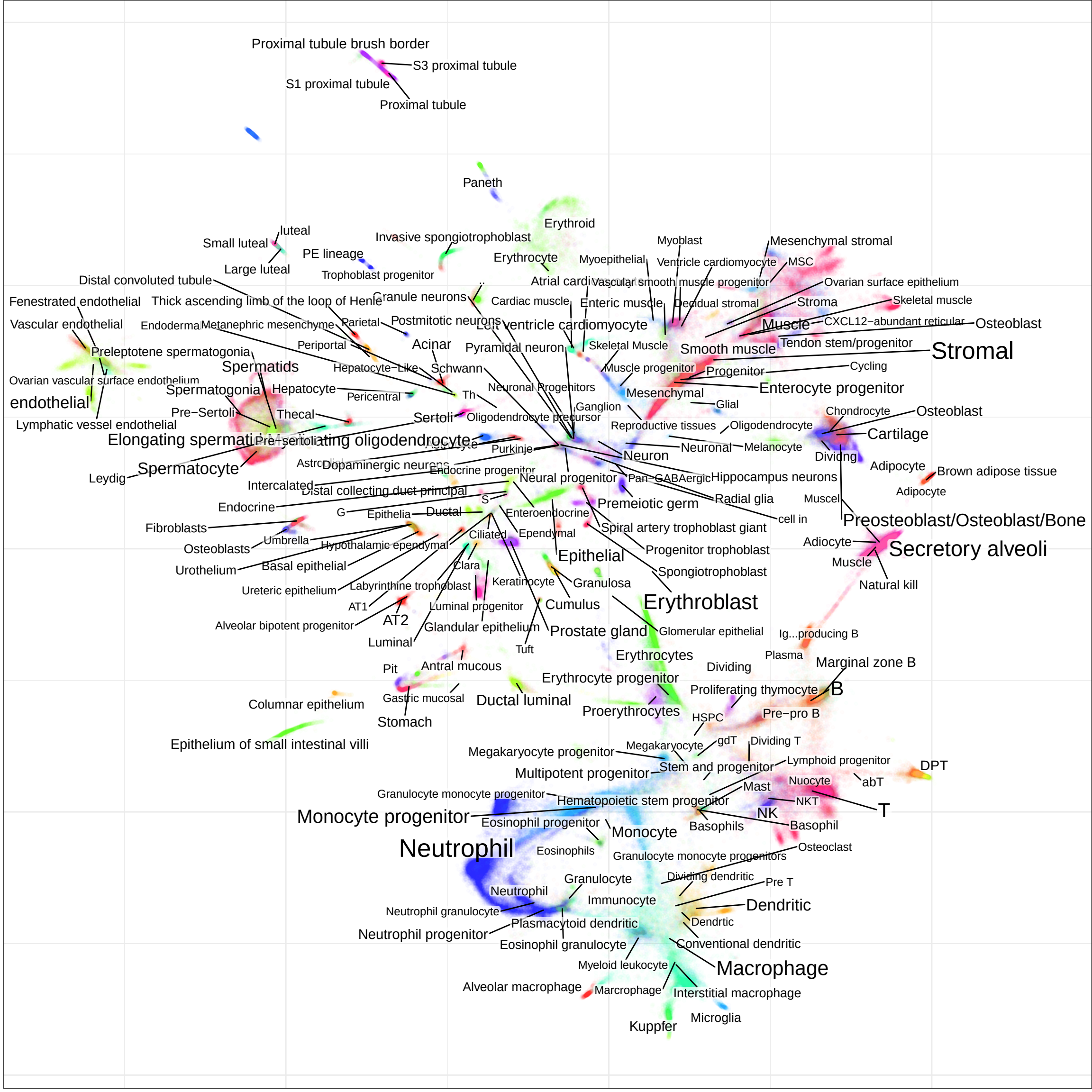
Proximal tubule brush border
S3 proximal tubule
S1 proximal tubule
Proximal tubule
Paneth
Erythroid
luteal
Small luteal
Large luteal
Invasive spongiotrophoblast
PE lineage
Trophoblast progenitor
Erythrocyte
Myoblast
Mesenchymal stromal
Myoepithelial
Ventricle cardiomyocyte
MSC
Distal convoluted tubule
Atrial cardi
Vascular smooth muscle progenitor
Ovarian surface epithelium
Fenestrated endothelial
Thick ascending limb of the loop of Henle
Granule neurons
Cardiac muscle
Enteric muscle
Decidual stromal
Stroma
Skeletal muscle
Vascular endothelial
Endoderma
Metanephric mesenchyme
Parietal
Postmitotic neurons
Left ventricle cardiomyocyte
Muscle
CXCL12−abundant reticular
Osteoblast
Periportal
Acinar
Pyramidal neuron
Skeletal Muscle
Smooth muscle
Tendon stem/progenitor
Stromal
Preleptotene spermatogonia
Spermatids
Hepatocyte−Like
Schwann
Muscle progenitor
Progenitor
Cycling
Ovarian vascular surface endothelium
Spermatogonia
Hepatocyte
Th
Neuronal Progenitors
Enterocyte progenitor
Pericentral
Mesenchymal
endothelial
Ganglion
Glial
Pre−Sertoli
Thecal
Sertoli
Oligodendrocyte precursor
Chondrocyte
Osteoblast
Lymphatic vessel endothelial
Reproductive tissues
Oligodendrocyte
Cartilage
Elongating spermati
Pre−sertoli
ating oligodendrocyte
Neuronal
Melanocyte
Purkinje
Dividing
Neuron
Spermatocyte
Adipocyte
Brown adipose tissue
Leydig
Dopaminergic neurons
Endocrine progenitor
Neural progenitor
Pan−GABAergic
Hippocampus neurons
Adipocyte
Intercalated
Distal collecting duct principal
Radial glia
Muscel
Endocrine
S
Premeiotic germ
G
Epithelia
Ductal
Enteroendocrine
cell in
Preosteoblast/Osteoblast/Bone
Fibroblasts
Spiral artery trophoblast giant
Umbrella
Ciliated
Ependymal
Adiocyte
Secretory alveoli
Osteoblasts
Hypothalamic ependymal
Progenitor trophoblast
Epithelial
Muscle
Urothelium
Basal epithelial
Clara
Spongiotrophoblast
Natural kill
Labyrinthine trophoblast
Keratinocyte
Granulosa
Ureteric epithelium
Erythroblast
AT1
Luminal progenitor
Cumulus
AT2
Alveolar bipotent progenitor
Glandular epithelium
Prostate gland
Glomerular epithelial
Ig...producing B
Luminal
Tuft
Plasma
Erythrocytes
Marginal zone B
Pit
Antral mucous
Dividing
Erythrocyte progenitor
Proliferating thymocyte
B
Columnar epithelium
Gastric mucosal
Ductal luminal
Proerythrocytes
Pre−pro B
Stomach
HSPC
Epithelium of small intestinal villi
Megakaryocyte
gdT
Dividing T
Megakaryocyte progenitor
Lymphoid progenitor
DPT
Stem and progenitor
Multipotent progenitor
Nuocyte
abT
Mast
Granulocyte monocyte progenitor
Hematopoietic stem progenitor
NKT
T
Monocyte progenitor
NK
Eosinophil progenitor
Basophils
Basophil
Monocyte
Neutrophil
Eosinophils
Osteoclast
Granulocyte monocyte progenitors
Granulocyte
Dividing dendritic
Pre T
Neutrophil
Immunocyte
Dendritic
Neutrophil granulocyte
Dendrtic
Plasmacytoid dendritic
Neutrophil progenitor
Eosinophil granulocyte
Conventional dendritic
Myeloid leukocyte
Macrophage
Alveolar macrophage
Marcrophage
Interstitial macrophage
Microglia
Kuppfer